

Spectrum of Sinonasal Lesions with Expression of p16 and Ki-67 in Premalignant Lesions and Squamous Cell Carcinomas

MADHUMITA PAUL¹, SUCHANDRA RAY², MOUMITA SENGUPTA³, ARUNABHA SENGUPTA⁴

ABSTRACT

Introduction: Sinonasal masses are heterogeneous group of non-neoplastic and neoplastic lesions originating from epithelial, mesenchymal, haematolymphoid and neuroendocrine cells. Exact categorization and aetiological evaluation by histopathological and additional immunohistochemical examination are essential for individualized treatment.

Aim: To evaluate the clinico-epidemiological variables of sinonasal lesions and to determine the role of Human Papilloma Virus (HPV) infection along with its correlation with Ki-67 level in squamous cell carcinomas and precursor lesions.

Materials and Methods: An observational and cross-sectional study was performed in a tertiary care hospital, in the Department of Pathology in collaboration with the Department of Otorhinolaryngology over 18 months from January 2015 to June 2016 including 87 patients. Haematoxylin and Eosin (H&E) stained sections were examined and reported according to

WHO category. During immunohistochemical study with Ki-67 and p16, squamous lesions were categorized as Inflammatory Polyp (IfP), Inverted Papilloma (IvP), Exophytic Papilloma (EP), Squamous Cell Carcinoma arising in pre-existing Inverted Papilloma (IvP with SCC), Squamous Cell Carcinoma (SCC) and Sinonasal Undifferentiated Carcinoma (SNUC).

Results: Among 87 cases, 39(44.83%) non-neoplastic lesions, 21(24.14%) benign neoplastic lesions and 27(31.03%) malignant neoplastic lesions were found. Ki-67 Labelling Index gradually increased from IfP (3.82%) to SNUC (85%). Expression of p16 was highest (50%) in IvP with SCC group and SNUC group than 33.3% in IvP group and SCC group.

Conclusion: Simultaneous evaluation of p16 expression and cell cycle proliferation marker (Ki-67) revealed significant difference. Thus, HPV plays a pivotal role in oncogenesis and malignant transformation in squamous sinonasal lesions.

Keywords: Human Papilloma Virus, Sinonasal mass, Squamous lesions

INTRODUCTION

The nasal cavity and the paranasal sinuses-including the maxillary, ethmoid, sphenoid and frontal sinuses are collectively termed as the "sinonasal tract" which is anatomically and embryologically distinct from nasopharynx. Neoplasms arising from these structures show similar histological variants and differ only with regards to location and clinical symptomatology [1]. They are one of the most common pathologies of the head and neck. Most of the sinonasal lesions are inflammatory with neoplasms comprising of 3% of all head and neck tumours and <1% (0.2-0.8%) of all malignant tumours [2]. But higher rates are recorded in Japan and certain parts of China and India [3]. Identification of risk factors for sinonasal neoplasm and elucidating the changes in epithelium that precede the development of malignancy is the matter of interest for the past few decades. Risk factors like wood dust and other occupational exposure have been associated with the development of certain sinonasal cancers, like a rare subtype of intestinal type adenocarcinomas. Identification of human papilloma virus has been associated with both neoplastic and non-neoplastic tumours of sinonasal tract particularly in Schneiderian papilloma. However, detection rate ranges from 0-100% [4].

A number of potentially useful biomarkers are being investigated for this purpose, and these include p16 INK4a, HPV E6/E7 mRNA and novel methylation assay. p16 is a CDK-inhibitor tumour suppressor protein known to be overexpressed in HPV-positive head and neck squamous cell carcinomas. The Rb pathway deregulation is brought by the overexpression of E7, which in turn activates the negative feedback loop and leads to cellular accumulation of p16. Thus, it is used as a surrogate marker of HPV [5].

Ki-67 is a cell-cycle associated human nuclear protein which is expressed with cell proliferation and thus widely used in pathology as a proliferation marker to measure the growth fraction of cells in human tumours [6].

Thus, the purpose of this study was to detect the expression of cell cycle protein p16 and cell nuclear proliferating marker Ki-67 in squamous cell carcinoma and its precursor sinonasal lesions using immunohistochemistry.

MATERIALS AND METHODS

An observational and cross-sectional study was carried out after approval by the Ethics committee in a tertiary care hospital, in the Department of Pathology. This study included 87 patients attending the Department of Otorhinolaryngology with complaints suggestive of masses arising from the sinonasal tract.

Biopsies were taken from all these and the specimens were fixed with 10% neutral buffered formalin, and sections were processed by conventional methods. Original diagnoses were obtained on the initial H&E slides. Special stain Periodic Acid-Schiff (PAS) was done to demonstrate fungal organisms in sections of non-neoplastic masses.

Sinonasal squamous lesions were categorized as inverted papilloma, exophytic papilloma, squamous cell carcinoma arising in pre-existing inverted papilloma, squamous cell carcinoma and sinonasal undifferentiated carcinoma.

Immunohistochemistry

Suitable blocks of neoplastic masses were selected and 4µm sections were cut for further immunohistochemical staining using

Ki-67 (Novocastra ready-to-use monoclonal mouse anti Ki-67 antibody-RTU-Ki67-MM1) and p16 (Biogenex monoclonal mouse anti-p16 antibody -G175-405) antibody. Positive and negative controls were stained simultaneously.

Evaluation of Ki-67 staining: Only nuclear staining of epithelial cell was considered.

Intensity of immunohistochemical staining- It was assessed subjectively based on brown colour exhibited by antigen, antibody and chromogen complex. It was graded as follows: Negative (no colour), Mild (light brown colour), Moderate (dark brown colour), Intense (very dark brown colour) [Table/Fig-1].



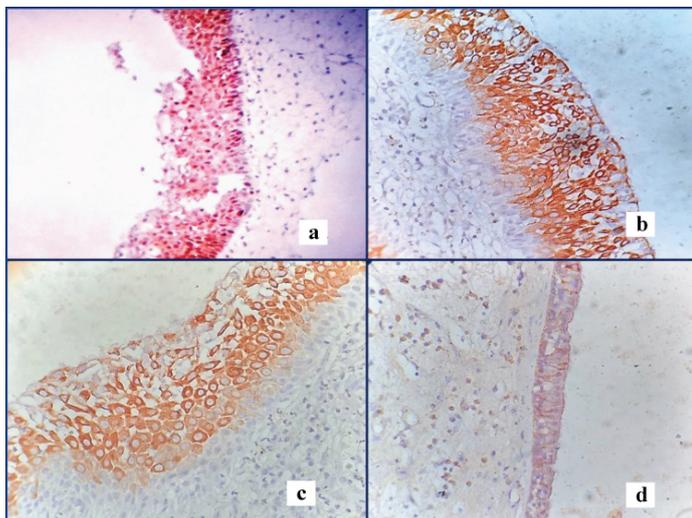

[Table/Fig-1]: Figure showing different intensity and distribution of Ki-67: a) moderate intensity (10X); b,c) intense staining (10X); d. mild intensity (40X).

Distribution of staining: It was graded as: confined to only basal layer, both basal and suprabasal layer or all layers of epithelium.

Expression pattern of staining- It was analysed semi-quantitatively as number of positive cells per 100 basal or para basal cells and was finally recorded as percentage: 0-5%=0, 6-25%=2, 26-60%=4, 61-99%=6 [6].

Ki-67 labelling index (Ki-67 LI) measures accurately ki-67 positive tumour cells.

Scoring of p16 expression: Positive when strong and diffuse nuclear and cytoplasmic staining was seen in 70% tumour cells [4].

STATISTICAL ANALYSIS

Chi-square test and One-way ANOVA were used as statistical test to establish difference in mean between different groups and more than two groups respectively. The difference in values was considered significant when p<0.05. Degree of agreement between p16 and Ki-67 was assessed by kappa statistics.

RESULTS

A total of 87 cases of sinonasal masses were received over a period of 18 months. Among these, 39(44.83%) non-neoplastic lesions, 21(24.14%) benign neoplastic lesions and 27(31.03%) malignant neoplastic lesions were found [Table/Fig-2]. Among 39 non-neoplastic cases, a majority of cases (33) were inflammatory polyps. Among 21 benign neoplastic cases, 7 cases were nasal papillomas. Out of total 27 malignant neoplastic cases, majority of cases (8) were squamous cell carcinoma.

A male predominance (69%) was seen both in the non-neoplastic and neoplastic categories. Both non-neoplastic and neoplastic sinonasal lesions occurred in the age group of 41-50 years. Most of the patients presented with nasal obstruction (89.7%) followed by epistaxis (64.4%) and rhinorrhea (35.6%). Most of the sinonasal lesions were unilateral (73%).

Broad Category	Histological Diagnosis	Number of Cases (N=87)	Percentage (N=%)
Non-Neoplastic Lesions	Inflammatory polyp	33	37.93
	Rhinosporidosis	4	4.60
	Actinomycosis	1	1.15
	Rhinoscleroma	1	1.15
Benign Neoplastic Lesions	Angiomatous polyp	6	6.90
	Angiofibroma	3	3.45
	Capillary haemangioma	1	1.15
	Glomangiopericytoma	1	1.15
	Sinonasal papilloma	7	8.05
	Nasal glioma	1	1.15
	Pleomorphic adenoma	1	1.15
	Fibrous dysplasia	1	1.15
Malignant Neoplastic Lesions	Squamous cell carcinoma	8	9.20
	Low-grade transitional carcinoma	1	1.15
	Sinonasal undifferentiated carcinoma	2	2.30
	Undifferentiated nasopharyngeal carcinoma	3	3.45
	Intestinal-type adenocarcinomas	1	1.15
	Non Hodgkin lymphoma	3	3.45
	Myeloid sarcoma	1	1.15
	Primitive neuroectodermal tumour	3	3.45
	Olfactory Neuroblastoma	2	2.30
	Mucosal malignant melanoma	1	1.15
	Adenoid cystic carcinoma	1	1.15
	Rhabdomyosarcoma	1	1.15

[Table/Fig-2]: Table showing distribution of all sinonasal lesions.

Majority of the sinonasal lesions showed both nasal cavity and paranasal sinus involvement (47%) followed by only nasal cavity involvement (40%). Among the paranasal sinuses, maxillary sinus was most commonly involved.

Ki-67 expression [Table/Fig-3-5]

a) Inflammatory Polyp (IfP): Staining was mostly mild (18 cases), eight cases showed intense staining and it was limited only in the basal layer with a mean Labelling Index (LI) of 3.82 and Standard Deviation (SD) 4.97. Two cases were negative.

b) Inverted Papilloma (IvP): Four cases showed only basal staining and two cases showed both basal and suprabasal staining.

INTENSITY	IfP	IvP	EP	IvP with SCC	SCC	SNUC
Negative	2	0	0	0	0	0
Mild	18	3	0	0	0	0
Moderate	5	2	1	2	0	0
Intense	8	1	0	0	6	2
Total	33	6	1	2	6	2
$\chi^2=31.823, p=0.0068^*$						

[Table/Fig-3]: Table showing distribution of intensity of staining of Ki-67 in squamous sinonasal lesions.

STAINING	IfP	IvP	EP	IvP with SCC	SCC	SNUC
Negative	2	0	0	0	0	0
Basal	31	4	0	0	0	0
Basal +Suprabasal	0	2	1	2	0	0
All layers	0	0	0	0	6	2
Total	33	6	1	2	6	2
$\chi^2=85.108, p=<0.0001^*$						

[Table/Fig-4]: Table showing distribution of pattern of staining for Ki-67 antibody in squamous sinonasal lesions.

STAINING	lfP	lvP	EP	lvP with SCC	SCC	SNUC
0-5%	23	0	0	0	0	0
6-25%	10	4	0	0	0	0
26-60%	0	2	1	1	0	0
61-99%	0	0	0	1	6	2
Total	33	6	1	2	6	2
$\chi^2=79.500, p<0.0001^*$						

[Table/Fig-5]: Table showing distribution of labelling index of Ki-67 in squamous sinonasal lesions.

Staining was mostly mild (three cases) and LI ranged from 6-60%. Mean LI was 26 with SD of 10.49.

c) Exophytic Papilloma (EP): Only one case was found that showed moderate basal and supra basal staining with LI of 40.

d) Inverted Papilloma with Squamous cell carcinoma (lvP with SCC): Two cases showed moderate basal and supra basal staining with mean LI of 60 and SD 2.82.

e) Squamous Cell Carcinoma (SCC): All the six cases showed intense staining of all the layers with LI ranging from 65-85%. Mean LI was 75 and SD was 7.07.

f) Sinonasal Undifferentiated Carcinoma (SNUC): All two cases showed intense full thickness staining with mean LI of 85 and SD 4.24.

Ki-67 labelling Index was gradually increasing from lfP (3.82%)



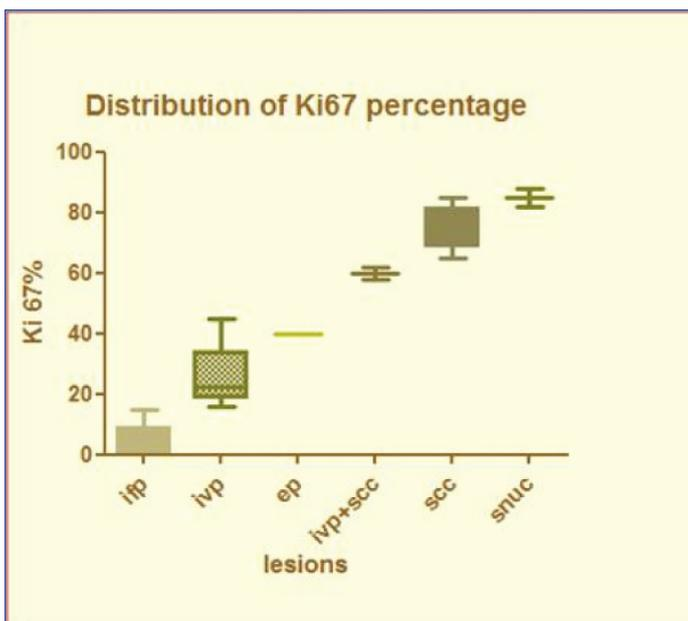

[Table/Fig-6]: Box-and-whisker plot showing distribution of Ki-67 percentage.

towards SNUC (85%). Box-and-whisker plot showing Ki-67% is presented as [Table/Fig-6].

p16 EXPRESSION [Table/Fig-7,8]

Expression of p16 was highest in both lvP with SCC group and SNUC group compared to 33.3% in lvP group and SCC group.

Correlation between p16 and Ki-67 showed moderate agreement

p16	lfP	lvP	EP	lvP+SCC	SCC	SNUC
Positive	2	2	1	1	2	1
Negative	31	4	0	1	4	1

[Table/Fig-7]: Distribution of p16 expression in squamous sinonasal lesions.



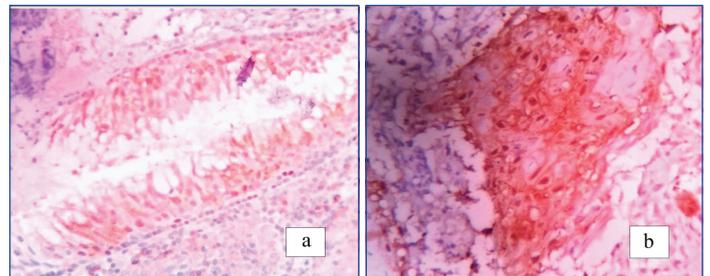

[Table/Fig-8]: a) negative p16 expression (40X); b) positive p16 expression (40X).

(composite K=0.53) calculated according to Wilson-efficient score method.

DISCUSSION

Sinonasal neoplasms are rare tumours overall. Very few studies have dealt with the correlation of its biological behaviour and histological features. Most of the squamous lesions follow a benign course for a long duration before malignant transformation. Till date, only few specific biomarkers like p53, Rb and Ki-67 that can predict the malignant transformation of these squamous lesions [7]. Various studies reveal that HPV infection is one of the important factors in the aetiopathogenesis of inverted papilloma. The progression of productive high risk HPV infection to the neoplastic process involves an array of changes in the viral gene expression. A number of potentially useful biomarkers are being investigated for this purpose and they include p16 INK4a, HPV E6/E7 mRNA and noble methylation assay [8]. p16 and Ki-67 were used in our study to recognize the histologically significant lesions and role of HPV in its aetiology.

Out of 87 cases of sinonasal masses, 39(44.83%) non-neoplastic lesions, 21(24.14%) benign neoplastic lesions and 27(31.03%) malignant neoplastic lesions were found. Among all lesions, inflammatory polyp (37.93% of total 87 cases) was the commonest. which corroborated with the study done by Zafar U et al., [9]. Most of the lesions have male predominance as supported by Bhattacharya J et al., [10]. The mean age of presentation in our study was 38.2 years which is consistent with 39.4 years observed in other study [11]. Most of the patients presented nasal obstruction (85.06%) followed by epistaxis (60.92%) and rhinorrhea (34.48%). Similar result was documented in other study [11].

Though sinonasal epithelium is an uncommon site for neoplastic processes, still wide range of both epithelial and non-epithelial tumours occur here. Epithelial tumours are three times more common than non-epithelial tumours [12]. But in our study out of 48 neoplastic cases we found 24 epithelial cases (50%) and 24 non-epithelial cases.

Expression of p16 tumour suppressor protein has been proposed to be a surrogate marker for HPV infection [13]. Thus, p16 over expression is thought to mark the presence of biologically active HPV infection [8]. However Smith EM et al., found no concordance between p16 expression and presence of HPV infection in 20% head & neck cancers [14]. In our study, positive p16 expression was observed in 50% cases of SCC arising in pre-existing lvP. But individually lvP and SCC revealed positive p16 expression in 33.3% cases only. Yamashita et al., showed presence of Human papilloma virus infection in the sinonasal region in approximately 37.8% of lvPs and 27% of SCCs. This can conclude that HPV infection can induce malignant transformation of lvP by alternating the expression of cell cycle proteins. Only 1 case of EP showed positive p16 expression. Positive p16 expression was seen in 2 out of 33 cases of lfP as documented in previous study [8].

Ki-67 is a nuclear proliferative marker and labeling index of Ki-67 was highest in SNUC group followed by SCC and lvP with SCC group. A gradual increase in LI of Ki-67 was noted from non-neoplastic lfP group to benign neoplastic lvP group to malignant neoplastic SCC

group. A total of 31 out of 33 cases of lFp showed positive basal epithelial layer staining due to physiologically active proliferation of basal layer, but the rest of neoplastic lesions show basal, suprabasal or all layer Ki-67 expression. This concluded that epithelial proliferation increases as the lesion becomes more malignant. Study by Mumbuc et al., showed that both epithelial cell proliferation and Ki-67 LI was higher in lVP group than lFP group [15].

As Ki-67 is expressed in all proliferating cells, it is not a specific marker for neoplastic transformation. On the other hand, p16 is expressed specifically in the epithelium that underwent malignant transformation due to HPV infection. We found moderate agreement (composite K=0.53) between these two biomarkers.

LIMITATION

1. As squamous sinonasal lesions are rare, our study included only 17 such cases.
2. HPV DNA study could not be done, in positive p16 expression cases, due to lack of resources.

CONCLUSION

Simultaneous evaluation of p16 expression and cell cycle proliferation marker (Ki-67) revealed significant difference in squamous sinonasal lesions and its precursor lesions. Thus, HPV plays a pivotal role in oncogenesis and malignant transformation in squamous sinonasal lesions.

REFERENCES

- [1] Fletcher CDM. Diagnostic histopathology of tumours. 4th ed. Philadelphia: Elsevier Inc; 2013
- [2] Franchi A, Moroni M, Massi D, Paglerani M, Santucci M. Sinonasal Undifferentiated carcinoma, nasopharyngeal-type undifferentiated carcinoma, and keratinizing and nonkeratinizing squamous cell carcinoma express different cytokeratin pattern. *Am J Surg Pathol*. 2002;26(12):1597-04.
- [3] Barnes L., Eveson J.W., Reichart P., Sidransky D. (Eds). World Health Organization

- Classification of Tumours. Pathology and Genetics of Head and Neck Tumours, IARC Press: Lyon; 2005
- [4] Bishop JA, Guo TW, Smith DF, Wang H, Ogawa T, Pai SI, et al. Human papillomavirus-related carcinomas of the sinonasal tract. *Am J Surg Pathol*. 2013;37(2):185-92.
 - [5] Shinohara S, Kikuchi M, Tona R, Kanazawa Y, Kishimoto I, Harada H. Prognostic impact of p16 and p53 expression in oropharyngeal squamous cell carcinomas. *Jpn J Clin Oncol*. 2014;44(3):232-40.
 - [6] Humayun S, Ram Prasad V. Expression of p53 and ki-67 antigen in oral premalignant lesions and oral squamous cell carcinomas: An immunohistochemical study. *National Journal of Maxillofacial Surgery*. 2011;2(1):38-46.
 - [7] Oncel S, Cosgul T, Calli A, Calli C, Pinar E. Evaluation of P53, P63, P21, P27, Ki-67 in paranasal sinus squamous cell carcinoma and inverted papilloma. *Indian J Otolaryngol Head Neck Surg*. 2011;63(2):172.
 - [8] Yamashita Y, Hasegawa M, Deng Z, Maeda H, Kondo S, Kyuna A, et al. Human papillomavirus infection and immunohistochemical expression of cell cycle proteins pRb, p53, and p16INK4a in sinonasal diseases. *Infectious Agents and Cancer*. 2015;10:23.
 - [9] Zafar U, Khan N, Afroz N, Hasan SA. Clinicopathological study of nonneoplastic lesions of nasal cavity and paranasal sinuses. *Indian J Pathol Microbiol*. 2008;51(1):26-29.
 - [10] Bhattacharya J, Goswami BK, Banerjee A, Bhattacharyya R, Chakrabarti I, Giri A. A clinicopathological study of masses arising from sinonasal tract and nasopharynx in north Bengal population with special reference to neoplasms. *The Egyptian Journal of Otolaryngology*. 2015;31:98-104.
 - [11] Bist SS, Varshney S, Baunthiyal V, Bhagat S, Kusum A. Clinico-pathological profile of sinonasal masses: An experience in tertiary care hospital of Uttarakhand. *Natl J Maxillofac Surg*. 2012;3(2):180-86.
 - [12] Friedman I, Osborn DA. Tumours of the nose and paranasal sinuses—material and classification. In: Pathology of the granulomas and neoplasms of the nose and paranasal sinuses. Edinburg: Churchill Livingstone; 1982.100-02.
 - [13] Chung CH, Gillison ML. Human papillomavirus in head and neck cancer: its role in pathogenesis and clinical implications. *Clin Cancer Res*. 2009;15(22):6758-62.
 - [14] Smith EM, Wang D, Kim Y, Rubenstein LM, Lee JH, Haugen TH, et al. P16INK4a expression, human papillomavirus, and survival in head and neck cancer. *Oral Oncol*. 2008;44(2):133-42.
 - [15] Mumbuc S, Karakok M, Baglam T, Karatas E, Durucu C, Kibar Y. Immunohistochemical Analysis of PCNA, Ki67 and p53 in Nasal Polyposis and Sinonasal Inverted Papillomas. *The Journal of International Medical Research*. 2007;35(2):237-41.

PARTICULARS OF CONTRIBUTORS:

1. Resident Doctor, Department of Pathology, Institute of Postgraduate Medical Education and Research, Kolkata, India.
2. Associate Professor, Department of Pathology, Institute of Postgraduate Medical Education and Research, Kolkata, India.
3. Assistant Professor, Department of Pathology, Institute of Postgraduate Medical Education and Research, Kolkata, India.
4. Professor and Head, Department of Otorhinolaryngology, Institute of Postgraduate Medical Education and Research, Kolkata, India.

NAME, ADDRESS, E-MAIL ID OF THE CORRESPONDING AUTHOR:

Dr. Moumita Sengupta,
Flat No. A11, Snehaner Apartment, 1185 Newgaria, Kolkata-700094, India.
E-mail: moumitasengupta83@gmail.com

Date of Submission: **Nov 30, 2016**
Date of Peer Review: **Jan 18, 2017**
Date of Acceptance: **Jul 31, 2017**
Date of Publishing: **Nov 01, 2017**

FINANCIAL OR OTHER COMPETING INTERESTS: None.