Pathology Section

HER2 and *Helicobacter pylori* Status in Resected Gastric Cancers: A Pathological Study of a Gastroenterological Issue

SARASWATHY SREERAM¹, SHRIJEET CHAKRABORTI², RAMDAS NAIK³, DEBARSHI SAHA⁴, YESHWANTER RADHAKRISHNAN⁵, HANAGANAHALLI BASAVAIAH SRIDEVI⁵, SHARADA RAI7, CHAITHRA GOWTHUVALLI VENKATARAMANA⁵

ABSTRACT

Introduction: Human epidermal growth factor receptor 2 (HER2)/neu is a critical target for gastric carcinoma treatment utilizing trastuzumab. *Helicobacter pylori* is a well known causative agent of gastric carcinoma.

Aim: To study association of HER2/neu expression with the presence of *H. pylori* infection in resected carcinoma stomach patients.

Materials and Methods: A cross-sectional study of 85 gastrectomies received in the department from January 2010 to September 2014 was done. HER2/neu was studied using Immunohistochemistry (IHC) and Giemsa stain was used to detect presence of *H. pylori*. Chi-square test and Fisher's exact test were used, to test the correlation between the various parameters. A p-value <0.05 was considered significant.

Results: Our study population included 67 (78.8%) males, and 18 (21.2%) females, ranging from 22 to 84 years, mean 57.68 ± 12.12 years. HER-2 expression, graded from 0 to $3\pm$ was correlated with location, histologic type, grade, local invasion,

metastasis to lymph nodes, TNM tumour staging and *H. pylori* infection, graded from 0 to 3+ using Giemsa stain. HER2/neu 3+ was observed in intestinal type of gastric cancer (5/55, 9%) only. Scores 2+ and 3+ were more common in H. pylori-negative patients (5/26, 19.2%) than H. pylori-positive patients (4/59, 6.8%) (p=0.02). TNM stage, extent of local invasion and lymph node metastasis in intestinal gastric carcinomas correlated significantly with HER2/neu expression. H. pylori was present in 59 (69.4%) and absent in 26 (30.6%).

Conclusion: *H. pylori*-negative gastric cancer showed significant immunophenotypic HER2/neu overexpression i.e., *H. pylori* might protect against HER2 overexpression that correlated significantly with higher TNM stages of intestinal-type gastric cancer. In contrast, *H. pylori* infection correlated significantly with Lymph-Vascular Invasion (LVI) but was pN1/2+, thereby diminishing prognostic importance. *H. pylori* induced intestinal metaplasia was not significantly associated with intestinal-type gastric cancer.

Keywords: Gastric carcinoma, Giemsa, Immunohistochemistry, HER2/neu expression

INTRODUCTION

Gastric cancer is the fifth most common cancer and the third most frequent cancer associated with death in the world [1]. In India, gastric carcinoma is the fifth most common cancer among males and seventh most frequent cancer among females [2].

Helicobacter pylori is a pathogen in stomach that affects approximately 50%-60% of the global population [3]. In 1994, the World Health Organization declared that *H. pylori* was a causative agent of gastric carcinoma. Gastric carcinoma develops in time due to genomic damage. The genes associated are cytotoxic Vac A and Cytotoxin associated gene A (Cag A) [4]. Studies in countries such as India, Bangladesh, Pakistan, Saudi Arabia, Israel, Thailand, Malaysia and Iran have recorded an increased incidence of *H. pylori* infection along with a reduced frequency of carcinoma stomach [5,6].

The HER2 protein has been evaluated extensively and found amplified in 20% in breast cancers. The role of HER2 overexpression in gastric adenocarcinomas is estimated at 7-34% in gastric cancer and is related to poor survival rates [7]. With few reports from India, our aim was to study the same at a tertiary care center in Southern India [8-11]. We have also tried to study the association of HER2/ neu and *H. pylori* with other clinicopathological parameters.

H. pylori has a key role in HER2/neu expression in gastric mucosa. Studies indicate a decrease of Epidermal Growth Factor (EGF) and Epidermal Growth Factor Receptor (EGFR) levels in the tissue with *H. pylori* eradication [12]. In our study, association of HER2/neu

Journal of Clinical and Diagnostic Research. 2017 Oct, Vol-11(10): EC01-EC05

status with presence of *H. pylori* has been studied as one of the objectives. Studies on relationship of these parameters have been seldom performed in India.

MATERIALS AND METHODS

This cross-sectional study was conducted in a tertiary care hospital and medical college in Southern India. A total of 85 patients who had undergone subtotal or total gastrectomy for gastric cancer between January 2010 and September 2014 were included in the study. Mucosal biopsies were excluded. The proximal gastric cancers, which were included in esophageal or gastro-esophageal cancers, as per AJCC 7th edition, were excluded from our study [13]. Institutional Ethics Committee approval was sought. All cases with microscopic evidence of malignancy were included and all non-neoplastic lesions were excluded. The patients were separated into five groups: (i) <40 years; (ii) 41-50 years; (iii) 51-60 years; (iv) 61-70 years; and (v) >70 years. Clinical data, including age, sex, symptoms and metastatic sites were collected from the medical records. Three pathologists did careful screening of all the slides and a consensus opinion was recorded.

All specimens were fixed in formalin, analysed with routine Haematoxylin and Eosin (H&E) staining, HER2/neu status by IHC and *H. pylori* by Giemsa staining from uninvolved gastric tissue adjacent to tumour. HER2 IHC was done on formalin-fixed, paraffin-embedded tissue. Anti-HER 2/neu (4B5) Mouse Monoclonal Primary Antibody kit (Catalog no: AN753-5M, BioGenex Diagnostics, Hyderabad, India) was used following the manufacturer's instructions. Antigen retrieval and unmasking was done by microwave irradiation for 10 minutes, three to four times. HER2/neu immunoreactivity was evaluated according to the previously defined scoring system proposed by Ruschoff et al., [Table/Fig-1] [14].

HER2/neu IHC Score	HER2/neu IHC Pattern in Surgical Specimen	HER2/neu Expres- sion Assessment		
0	No reactivity or membranous reactivity in <10% of cancer cells	Negative by IHC		
1+	Faint or barely perceptible membranous reactivity in ≥10% of cancer cells; cells are reactive only in part of their membrane	Negative by IHC		
2+	Weak to moderate complete, basolateral or lateral membranous reactivity in >10% of tumour cells	Equivocal or weakly positive by IHC		
3+	Strong complete, basolateral or lateral membranous reactivity in ≥10% of cancer cells	Positive		
[Table/Fig-1]: Grading system used for HER2/neu [14].				

All cases of 3+ scores were considered HER2/neu positive along with 2+ scores. The 2+ scores were also considered positive based on the observation that these patients also benefit from Trastuzumab therapy [14]. *H. pylori* colonization density using Giemsa (Merck, Mumbai, India) staining was graded from 0 to 3+ by a system proposed by Choudhary et al., [15].

- Negative (Grade 0): H. pylori not detected;
- 1+ (Grade I): Occasional curved bacilli detected after an extensive search;
- 2+ (Grade II): *H. pylori* seen in fair number or in occasional clusters per 3 to 5 oil immersion fields in the mucus gland crypts or lumen in superficial submucosal lamina propria;
- 3+ (Grade III): Numerous bacilli in groups or in clusters present in almost oil immersion fields in the mucus layers.

Associations between HER2/neu and gender, tumour site, LVI, and histological subtype were analysed. Correlation of HER-2 status and *H. pylori* was also studied.

STATISTICAL ANALYSIS

Clinical and morphological characteristics were expressed as median and percentage. Chi-square test and Fisher's exact test were used, to test the correlation between HER2 expression and the demographic (age, sex) and pathological (histological type, site, extent of local invasion, TNM staging, lymph node status, distant metastasis) variables. Statistical Package for Social Sciences (SPSS Inc, Chicago, IL, USA) Version 20.0, IBM was used to analyse the data. A p-value <0.05 was considered as statistically significant.

RESULTS

A total of 85 gastrectomy specimens were included in the study. Age of the patients ranged from 22 to 84 years and mean age was 57.68±12.12 years, of which 67 (78.8%) were males and 18 (21.2%) were females. Out of the 85 cases studied, most cases 32% (27/85) were between 51 and 60 years while the least, 9% (8/85) <40 years. Location-wise, 78 of the 85 tumours were in the pyloric antrum and 7 in the body. All were adenocarcinomas. Fifty-five tumours (64.7%) were of the Lauren's intestinal type and 35.3% (30) were diffuse. Mixed carcinomas were not seen within the study period. [Table/ Fig-2] shows the clinical and pathological characteristics of patients included in the study.

Most of the tumours 38.8% (33/85) were in T4a stage whereas, 9.4% (8/85) of the cases were in the early stage (T1b). Out of all the cases, 14.1% (12/85), 34.1% (29/85), 47.1% (40/85) and 4.7% (4/85) were in pathological TNM stage I, II, III and IV respectively. Out of the 85 cases, 64 cases (83.5%) were Score 0 and five cases (5.9%) were Score 1 for HER2/neu by IHC and hence are negative. Four cases

Parameter		Number (n=85)	%
Gender	Male	67	78.8
	Female	18	21.2
Age range (Years)	22-84, 57.68+12.12 (Mean)		
Surgery type	Subtotal	74	87.1
	Total	11	12.9
H. pylori	Positive	59	69.4
	Negative	26	30.6
Tumour site	Antrum	78	91.8
	Corpus	7	8.2
Histological type	Intestinal	55	64.7
	Diffuse	30	35.3
	1	12	14.1
010		29	34.1
Stage	111	40	47.1
	IV	4	4.7
[Table/Fig-2]: Clin study.	icopathological c	haracteristics of the patients in th	ne present

(4.7%) were weakly positive (Score 2+) and twelve cases (14.1%) were strongly positive (Score 3+) [Table/Fig-3]. HER2/neu grade showed a significant correlation with intestinal type of carcinoma (14/16 HER2/neu positive cases, 87.5%, p=0.0429) and tumour TNM stage (16/16 cases >Stage II, 100%, p=0.018). However, HER2/neu status did not correlate significantly with tumour site (p=1.0).

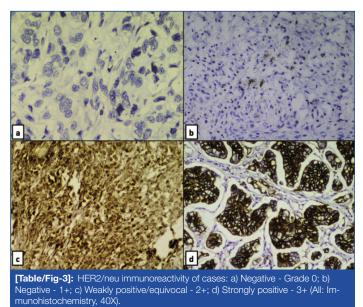

Adjacent mucosa showed severe *H. pylori* colonization only in 7.1% (6/85) cases, whereas it was moderate, mild and absent in 17.6% (15/85), 44.7% (38/85) and 30.6% (26/85) of cases respectively. Warthin Starry stain was done only in one case just for illustration purpose [Table/Fig-4]. Thirty eight of 55 (69.1%) intestinal type and 21/30 (70%) diffuse type adenocarcinomas demonstrated H. pylori by Giemsa stain in the adjacent mucosa. Severe colonization of H. pylori was seen in 3/30 (10%) of diffuse type, whereas it was 3/55 (5.5%) in intestinal type, which was statistically insignificant (p=0.73). *H. pylori* infection did not discriminate between intestinal (38/55, 69.1%) and diffuse (21/30, 70%) gastric cancer. Of the patterns of gastritis H. pylori caused, we found an associated intestinal metaplasia in 12 cases of intestinal gastric cancer and 4 cases of diffuse gastric cancer. According to H. pylori status, statistical significance was not present for gender, tumour location, and tumour histology (p=0.387, p=0.615, p=0.19, respectively). Relationship between HER2/neu and H. pylori is shown in [Table/ Fig-5]. HER2/neu expression showed a negative correlation (r=

-0.252) with density of *H. pylori* colonisation and was statistically significant using Spearman rank correlation (p-value = 0.020).

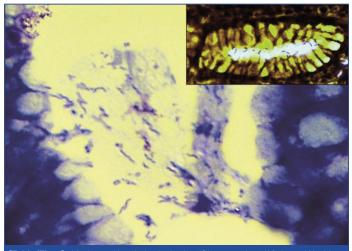

[Table/Fig-4]: Moderate *H. pylori* colonization (Giemsa stain, 10X), Inset: Warthin-Starry stain (100X).

Pathological parameters		HER2/neu Positive	HER2/neu negative		
H. pylori	Positive	10	59		
	Negative	6	20		
Histology	Intestinal	14	41		
	Diffuse	2	28		
Stage	I	0	12		
	П	2	27		
	III	12	28		
	IV	2	2		
Localization	Pyloric antrum	15	63		
	Corpus	1	6		
[Table/Fig-5]: Association of pathological parameters and HER2/neu.					

DISCUSSION

Peptic ulcer disease, caused by pathogenic *H. pylori*, is a common problem in India. *H. pylori* has been detected in 95% of duodenal ulcers and 70%-80% of gastric ulcers [4]. *H. pylori* is also implicated in the etiology of gastric cancer. *H. pylori* and gastric cancer have been linked at varied rates (69%-97%) from several studies [16-18]. The eastern and southern areas of India show relatively increased prevalence of gastric cancer than Northern India [19]. Pandey A et al., observed that Indians are extremely prone to infection with carcinogenic H. pylori [20]. Nevertheless, due to the current sweeping abuse of antibiotics in the treatment of gastroenterological diseases, carcinogenic progression of *H. pylori* associated lesions has been stalled [21].

Research done on H. pylori infection in gastric cancer in different areas of India shows 50%-80% H. pylori positivity, concordant with 69.4% incidence detected in the present study [4,22]. Few studies done in India did not show any relation between H. pylori colonization and stomach cancer [23,24]. Kate V et al., studied 50 cases of gastric carcinoma along with 50 controls with non-ulcer dyspepsia. They found H. pylori infection less frequently in gastric carcinoma (38%) than those with non-ulcer dyspepsia (68%) [23]. Khanna AK et al., showed that 64.7% cases of gastric carcinoma and 74.4% cases of non-ulcer dyspepsia had colonization with H. pylori [24]. Meta-analysis by Huang JQ et al., in 2003 showed that H. pylori infection increases the risk of gastric cancer, both intestinal and diffuse types [25]. In our study as well, both intestinal and diffuse types of carcinoma showed equal incidence of H. pylori infection (intestinal, 38/55, 69.1%; diffuse, 21/30, 70%). Severe colonization was seen in 10% (3/30) of diffuse type whereas it was 5.5% (3/55) in intestinal type, an observation concordant with the results of Pereira et al., as well as Sipponen P et al., [26,27]. E-cadherin is a protein involved in cell to cell and cellular basal membrane adhesions. Loss of E-cadherin in tumours causes invasive progression of comparatively benign and rapid progression of tumours showing metastatic behaviour. Mutations in E-cadherin gene are seen mostly in poorly differentiated and diffuse type of cancers. Terres AM et al., found a highly significant association between *H. pylori* infection and E-cadherin protein loss (p<0.001), but the current study failed to reveal any significant association of dense *H. pylori* colonization with diffuse gastric cancer (p=0.73) [28].

Conversely, Araujo-Filho I et al., recorded a higher incidence of *H. pylori* infection in intestinal than diffuse type cancers [29]. Few other studies have also revealed significantly higher rates of *H. pylori* in intestinal type than the diffuse type of gastric cancer, the incidence ranging from as low as 27% to as high as 92% [30]. *H. pylori*-related gastritis has been proved to have a role in development of intestinal type of gastric cancer by indirectly inducing p53 mutations [31].

H. pylori colonization has been significantly related to intestinal metaplasia and dysplasia of precancerous lesions. Studies show that intestinal type of adenocarcinoma development is closely related to intestinal metaplasia [32]. In the present study, we found *H. pylori* associated intestinal metaplasia in 12 cases of intestinal gastric cancer. Intestinal metaplasia did not significantly correlate with intestinal type of cancer (Chi-square test, p=0.51), as per our study. A study with a bigger sample size over a longer period of time would have revealed a significant correlation. All atrophic gastritis cases showed intestinal type of cancer in association with strong *H. pylori* positivity. This finding, along with the high rate of occurrence of chronic gastritis in adjacent tissue, could be a predisposing condition for gastric carcinoma in our patient population.

Protein overexpression and high amplification of HER2/neu are seen in gastric carcinoma similar to breast carcinoma with few differences [33]. A 2+ score implying moderate/weak staining shows complete or basolateral membranous staining in $\geq 10\%$ of the cells with a weak to medium intensity visible under medium magnification. A 3+ score implying strong staining implies complete or basolateral membranous staining in $\geq 10\%$ of the neoplastic cells with very strong intensity visible under the lowest magnification. Both 3+ and 2+ scoring patients benefit from trastuzumab therapy [14]. Thus, 2+ score was considered positive in our study.

It should be pointed out that the present study was purely based on IHC and we have considered 2+ as weak positive. The 2+ results should be further be evaluated by Chromogenic In Situ Hybridisation (CISH)/ Fluoresecent In Situ Hybridisation (FISH) methods according to the current recommendations [14]. One of the drawbacks of our study is that the IHC 2+ cases were not confirmed by FISH analysis as per protocol due to economic constraints, and hence, our HER2/ neu positivity rate may actually be lower. HER2/neu studies have shown excellent concordance rate (>95%) between IHC and FISH, in IHC 0 and IHC 3+ cases. Hence, these scores do not need FISH confirmation [34]. Bsng et al. reported that 26% of the score 2+ were FISH positive for HER2/neu overexpression, while in a study done by Shan L et al., 28.8% of equivocal were positive on FISH evaluation [35,36].

Many studies exhibit high HER2/neu overexpression in Gastro Esophageal Junction (GEJ) cancers compared to gastric cancers. HER2/neu overexpression may even be higher in esophageal cancers [35]. However, as per AJCC 7th edition 2012, we have included only cancers below 5 cm of GEJ in our study [13]. Hence, this could also be a reason for the lower frequency of HER2/neu expression in our study. All the tumours that showed HER2/neu positivity in our study were in the antropyloric area.

Our study revealed a significant relation between presence of HER2/neu and higher stages of carcinoma. This is in contrast to the findings of Tewari M et al., and Rajagopal I et al., who did not find any correlation between HER2/neu and tumour stage [9,11]. Interestingly, all cases in our study that showed a strong HER2/neu positivity were of the intestinal type. Only two cases of diffuse cancer showed 2+ positivity. None of the strongly HER2/neu positive cases belonged to a stage less than TNM tumour stage III. We can safely conclude that HER2/neu expression could lead to a higher stage of cancer and hence, have a worse prognosis.

We studied an area away from tumour in gastrectomies that is considered to be ideal to detect the presence or absence of *H. pylori*. Interestingly, our study demonstrated a negative statistical correlation between staining intensities for HER2/neu and *H. pylori* (p=0.02). This observation could not be compared with that of published literature due to absence of any such precedent finding. Tegtmeyer N et al., observed that *H. pylori* infection leads to activation of receptor tyrosine kinases like EGFR and HER2/neu. They describe that this activation leads to epithelial cell scattering and increased mitotic activity in these cells [37].

LIMITATION

Constraints of our study are dearth of adequate follow up and small sample size. Further large-scale studies are to be done in the future. Also, the HER2/neu 2+ cases, which are considered as equivocal, were not confirmed to be positive by FISH analysis due to financial constraints.

CONCLUSION

In contrast to other studies, absence of H. pylori infection in our study correlated with higher expression of HER2/neu. The implicit corollary that H. pylori infection protected the gastric cancer from expressing HER2/neu may be true in this part of the world where H. pylori infection is commonplace. However, this needs to be explored further by large cohort studies. All HER2/neu positive cases showed a higher stage of the intestinal variant of the gastric cancer. Thus, HER2/neu overexpression correlates with higher stage and leads to worse prognosis of the intestinal type of gastric cancer. HER2/neu expression is minimally present in the diffuse type of gastric cancer. H. pylori infection did not discriminate between intestinal and diffuse gastric cancer. All atrophic gastritis cases showed intestinal type of cancer in association with strong H. pylori positivity. It may be safely surmised that H. pylori infection that caused atrophic pattern of gastritis progressed to intestinal type of cancer. Thus, the pattern of gastritis in *H. pylori* infection should be studied and if an atrophic pattern is found, the gastroenterologist may be cautioned to this effect.

ACKNOWLEDGEMENTS

The authors hereby acknowledge the technical help provided by Dr. Siddique of Bangalore Medical College.

REFERENCES

- Ferlay J, Soerjomataram I, Ervik M, Dorman F, Bray F. GLOBOCAN 2012: Cancer Incidence, Mortality and Prevalence Worldwide IARC Cancer Base. Lyon: IARC Press 2012.
- [2] Sharma A, Radhakrishnan V. Gastric cancer in India. Indian J Med Pediatr Oncol. 2011;32(1):12-6.
- [3] Deen NS, Huang SJ, Gong L, Kwok T, Devenish RJ. The impact of autophagic processes on the intracellular fate of *Helicobacter pylori*: more tricks from an enigmatic pathogen? Autophagy. 2013;9:639-52.
- [4] Misra V, Pandey R, Misra SP, Dwivedi M. Helicobacter pylori and gastric cancer: Indian enigma. World J Gastroenterol. 2014;20(6):1503-09.
- [5] Goh KL. Epidemiology of *Helicobacter pylori* infection in Malaysia-observations in a multiracial Asian population. Med J Malaysia. 2009;64:187-92.
- [6] Hirai I, Sasaki T, Kimoto A, Yamamoto Y, Azuma T, Mahachai V, et al. Infection of less virulent *Helicobacter pylori* strains in asymptomatic healthy individuals in Thailand as a potential contributing factor to the Asian enigma. Microbes Infect. 2010;12:227-30.

- [7] Bozzetti C, Negrl FV, Lagrasta CA, Crafa P, Bassano C, Tamagnini I, et al. Comparison of HER2 status in primary and paired metastatic sites of gastric carcinoma. Br J Cancer. 2011;26:1372-6.
- [8] Patil P S, Mehta S A, Mohandas KM. Over-expression of HER2 in Indian patients with gastric cancer. Indian J Gastroenterol. 2013;32(5):350.
- [9] Tewari M, Kumar A, Mishra RR, Kumar M, Shukla HS. HER2 expression in gastric and gastro-esophageal cancer: Report from a tertiary care hospital in North India. Indian J Sur. 2015;77(2):447–51.
- [10] Sekaran A, Kandagaddala RS, Darisetty S, Lakhtakia S, Ayyagari S, Rao GV, et al. HER2 expression in gastric cancer in Indian population—an immunohistochemistry and fluorescence in situ hybridization study. Indian J Gastroenterol. 2012;31:106–10.
- [11] Rajagopal I, Niveditha SR, Sahadev R, Preethan KN, Rajendra SG. HER2 expression in gastric and gastro-esophageal cancers. J Clin Diag Res. 2015;9(3):EC06-10.
- [12] Coyle WJ, Sedlack RE, Nemec R, Peterson R, Duntemann T, Murphy M, et al. Eradication of *Helicobacter pylori* normalizes elevated mucosal levels of epidermal growth factor and its receptor. Am J Gastroenterol. 1999;94:2885-9.
- [13] Edge SB, Byrd DR, Carducci MA, Compton CC, eds. AJCC Cancer Staging Manual. 7th ed. New York, NY: Springer; 2009.
- [14] Ruschoff J, Hanna W, Bilous M, Hofmann M, Osamura RY, Penault-Llorca F, et al. HER2 testing in gastric cancer: a practical approach. Mod Pathol. 2012;25:637– 50.
- [15] Choudhary CK, Bhanot UK, Agarwal A, Garbyal RS. Correlation of *H. pylori* density with grading of chronic gastritis. Indian J Pathol Microbiol. 2001;44(3):325-28.
- [16] Forman D. The prevalence of *H. pylori* infection in gastric cancer. Alimentary Pharmacol Ther. 1995;9:71-6.
- [17] Parsonnet J, Vandersteen D, Goates J, Sibley RK, Pritikin J, Chang Y. *Helicobacter pylori* in intestinal and diffuse type gastric adenocarcinoma. J Natl Cancer Inst. 1991;83:640-3.
- [18] Nomura A, Stemmermann GN, Chyou PH, Kato I, Perez-Perez GI, Blaser MJ. *Helicobacter pylori* infection and gastric carcinoma among Japanese Americans in Hawaii. N Engl J Med. 1991;325:1332-6.
- [19] Mohandas KM, Nagral A. Epidemiology of digestive tract cancers in India.
 II. Stomach and gastrointestinal lymphomas. Indian J Gastroenterol. 1998;17:24-7.
- [20] Pandey A, Tripathi SC, Mahata S, Vishnoi K, Shukla S, Misra SP, et al. Carcinogenic Helicobacter pylori in gastric pre-cancer and cancer lesions: Association with tobacco chewing. World J Gastroenterol. 2014;20(22):6860-8.
- [21] Ganguly NK, Arora NK, Chandy SJ, Fairoze MN, Gill JP, Gupta U, et al. Rationalizing antibiotic use to limit antibiotic resistance in India. Indian J Med Res. 2011;134:281-94.
- [22] Misra V, Misra SP, Singh MK, Singh PA, Dwivedi M. Prevalence of *H. pylori* in patients with gastric cancer. Indian J Pathol Microbiol. 2007;50:702-7.
- [23] Kate V, Ananthakrishnan N. *Helicobacter pylori* and gastric carcinoma: evidence for the link. Natl Med J India. 2000;13:329.
- [24] Khanna AK, Seth P, Nath G, Dixit VK, Kumar M. Correlation of *Helicobacter pyloriand gastric carcinoma*. J Postgrad Med. 2002;48:27-8.
- [25] Huang JQ, Zheng GF, Sumanac K, Irvine EJ, Hunt RE. Meta-analysis of the relationship between cagA seropositivity and gastric cancer. Gastroenterology. 2003;125:1636-44.
- [26] Pereira LPLB, Waisberg J, André EA, Zanoto A, Mendes Jr. JP, Soares HP. Detection of *Helicobacter pylori* in gastric cancer. Arq Gastroenterol. 2001;38:240-6.
- [27] Sipponen P, Kosunen T, Valle J, Riihela M, Seppala K. *Helicobacter pylori*nfection and chronic gastritis in gastric cancer. J Clin Pathol. 1992;45:319-23.
- [28] Terres AM, Pajares JM, O'Toole D, Ahern S, Kelleher D. *H. pylori* infection is associated with down regulation of E-cadherin: a molecule involved in epithelial cell adhesion and proliferation control. J Clin Pathol. 1998;5:410-2.
- [29] Araujo-Filho I, Brandao-Neto J, Pinheiro LAM, Azevedo IM, Freire FHMA, Medeiros AC. Prevalence of *Helicobacter pylori* infection in advanced gastric carcinoma. Arq Gastroenterol. 2006;43(4):288-92.
- [30] Fock KM, Ang TL. Epidemiology of *Helicobacter pylori* infection and gastric cancer in Asia. J Gastroenterol Hepatol. 2010;25:479-86.
- [31] Hibi K, Mitomi H, Kotzumi W, Tanabe S, Saigenji K, Okayasu I. Enhanced cellular proliferation and p53 accumulation in gastric mucosa chronically infected with *H. pylori*. Am J Clin Pathol. 1997;108:26-34.
- [32] Park YH, Kim N. Review of atrophic gastritis and intestinal metaplasia as a premalignant lesion of gastric cancer. J Cancer Prev. 2015;20:25-40.
- [33] Yarden Y. Biology of HER2 and its importance in breast cancer. Oncology. 2001;61:01-13.
- [34] Tafe LJ, Janjigian YY, Zaidinski M, Hedvat CV, Hameed MR, Tang LH, et al. Human epidermal growth factor receptor 2 testing in gastresophageal cancer: correlation between immunohistochemistry and fluorescence in situ hybridization. Arch Pathol Lab Med. 2011;135(11):1460-5.
- [35] Bang YJ, Van Cutsem E, Feyereislova A, Chung HC, Shen L, Sawaki A, et al. Trastuzumab in combination with chemotherapy versus chemotherapy alone for treatment of HER2-positive advanced gastric or gastro-oesophageal junction

cancer (ToGA): a phase 3, open-label, randomised controlled trial. Lancet. 2010;376(9742):687-97.

- [36] Shan L, Jianming Y, Ning Lu. HER 2 expression and relevant clinico-pathological features in gastric and gastroesophageal adenocarcinoma in Chinese population. Diag Pathol. 2013;8:76.
- [37] Tegtmeyer N, Wessler S, Backert S. Role of the cag pathogenicity island encoded type IV secretion system in *Helicobacter pylori* pathogenesis. FEBS J. 2011;278(8):1190-202.

PARTICULARS OF CONTRIBUTORS:

- 1. Assistant Professor, Department of Pathology, Kasturba Medical College, Manipal University, Mangaluru, Karnataka, India.
- 2. Associate Professor, Department of Pathology, Kasturba Medical College, Manipal University, Mangaluru, Karnataka, India.
- 3. Professor and Head, Department of Pathology, Yenepoya University, Mangaluru, Karnataka, India.
- 4. Associate Professor, Department of Pathology, Kasturba Medical College, Manipal University, Mangaluru, Karnataka, India.
- 5. Undergraduate Student, Department of Pathology, Kasturba Medical College, Manipal University, Mangaluru, Karnataka, India.
- 6. Associate Professor, Department of Pathology, Kasturba Medical College, Manipal University, Mangaluru, Karnataka, India.
- 7. Associate Professor, Department of Pathology, Kasturba Medical College, Manipal University, Mangaluru, Karnataka, India.
- 8. Assistant Professor, Department of Pathology, Kasturba Medical College, Manipal University, Mangaluru, Karnataka, India.

NAME, ADDRESS, E-MAIL ID OF THE CORRESPONDING AUTHOR:

Dr. Shrijeet Chakraborti,

Associate Professor, Department of Pathology, Kasturba Medical College, Lighthouse Hill Road, Hampankatta, Mangaluru-575001, Karnataka, India. E-mail: swameeram@gmail.com

FINANCIAL OR OTHER COMPETING INTERESTS: None.

Date of Submission: Jun 14, 2017 Date of Peer Review: Jun 28, 2017 Date of Acceptance: Aug 24, 2017 Date of Publishing: Oct 01, 2017