Dating of Acute and Subacute Subdural Haemorrhage: A Histo-Pathological Study

MURALI G RAO¹, DALBIR SINGH², RAKESH KUMAR VASHISTA³, SURESH KUMAR SHARMA⁴

ABSTRACT

Forensic Section

Introduction: Microscopic study of the organization of the Subdural Haemorrhage (SDH) verified against the time period can help us in the determination of its age which has serious medico-legal implications. Very few studies concerning the dating of SDH are present in the literature.

Aim: This study was conducted for dating the early subdural haemorrhage by routine histopathological stains.

Materials and Methods: A prospective analytical study was conducted during July 2009 to December 2010. A total of 100 cases (50 males and 50 females) fulfilling the inclusion

and exclusion criteria were included in this study. Routine histopathological staining of the subdural haematoma was done.

Results: Correlation between the frequency of a given histomorphological phenomenon and the length of the Post-Traumatic Interval (PTI) was evidential. All the histomorphological features, when correlated with PTI groups, were found to be statistically significant, except for Polymorphonuclear Leukocytes (PMN).

Conclusion: We concluded that routine histopathology was reliable in the dating of early subdural haemorrhages.

Keywords: Medico-legal, Polymorphonuclear leuckocytes, Post-traumatic interval, Subdural haematoma

INTRODUCTION

Road traffic accidents take about 1.3 million lives worldwide annually [1]. The incidence of traumatic brain injuries is 150/100,000, with a mortality rate of 20/100,000 and a casefatality rate of 10% [2-4]. Immediate deaths are seen in 25% of acute traumatic head injuries [3]. One more fact to be noticed is that deaths due to head trauma outnumber the deaths caused due to injury to any other region [5]. Acute Subdural Haematoma (SDH) is the collection of blood between the dural and the arachnoid layers of the meninges. It is one of the most common types of intracranial mass lesion associated with high mortality and morbidity.

The continuously altering nature of the SDH has often put the forensic community in a disadvantageous position about its duration and if improperly interpreted may lead to legal catastrophes in the fact that an innocent may be found guilty and a culprit vice versa. The occurrence of the external injuries, at least, can be related roughly to a particular time interval [6]. But in cases of SDHs which are often not associated with a fracture of the skull, cerebral contusions or any other visible brain injury, it becomes very much difficult to date even roughly. A lot of ambiguity regarding the same remains, especially when multiple traumatic events are detected in the same case. Hence in these cases, it is crucial to determine the time of occurrence of the event leading to SDH. Very few studies have described the histomorphological [7-9] and radiological [10-13] changes of injuries about its time of occurrence.

Barring a few studies in the west, most of which were conducted far back in the early part of the 20th century, there has been no study from India of SDHs for the determination of PTI. In the present study, histopathological changes following SDHs were correlated with known PTIs in medico legal perspective. This knowledge provides for resolving many complicated medico-legal issues related to the age of SDH, as well as in delineating the diagnostic and treatment modalities according to the age of SDH.

MATERIALS AND METHODS

After obtaining clearance from the ethical clearance committee of the Institute (PGIMER, Chandigarh), this prospective analytical

study was conducted during July 2009 to December 2010 in the Department of Forensic Medicine in collaboration with the department of Pathology and Neurosurgery. With a valid written informed consent of the legal heirs of the deceased, 100 cases (50 males and 50 females) above the age of 18yrs and treated conservatively for closed traumatic brain injury with SDH were included in this study. These cases were admitted to the emergency neurosurgery department with confirmed history of head trauma, known topography, exact manner, mode and time since the trauma. Cases with a history of ataxia, stroke, dementia, haemorrhagic tendencies (liver cirrhosis, anticoagulant treatment, and haemorrhagic diathesis), surgical treatment, known prior head injury, recurrent intracranial bleeding (as observed clinically and radiologically) and with more than one episode of epilepsy were excluded from this study. All the cases in the present study had a post mortem interval of less than 48 hours and were stored in cold chamber till the commencement of the autopsy.

Histological Procedure

Sections of the brain along with the dura mater were removed at the time of autopsy; great care was taken not to disturb the clot underlying the dura as it usually falls away from the underside of the dura. The specimen was fixed in 10% neutral buffered formalin for 20 days and embedded in paraffin. Sections of 5 micrometers were cut and prepared for routine light microscopy after staining with Haematoxylin and eosin (H&E), Perl's stain (Prussian blue reaction), Periodic Acid Schiff (PAS), and Masson's Trichrome.

Histopathological Evaluation

Histomorphological features of the dura and the clot such as Red Blood Cells (RBCs), Polymorphonuclear Leukocytes (PMN), macrophages, and red blood cell containing macrophages, haemosiderin containing macrophages, fibroblasts, collagen fibers, capillary proliferation and early membrane formation were examined by two independent observers blinded to survival time. The criteria for identification and differentiation of cell types were pragmatic. The red blood cells were grouped into three categories–intact, lysed and mixed depending on the morphological features. Subdural clot having red blood cells of normal size, shape and uniform staining properties were classified as intact. Lysed category comprised laked RBCs with variable staining properties and the mixed group having properties of both the intact and lysed categories. The neutrophils were graded semi- quantitatively depending on their counts in the clot/ dura-clot interface (extravascular) into 0, 1+, 2+, and 3+, with 0 representing very scarce/absent neutrophils, 1+ up to 3 clusters, 2+ more than three clusters, and 3+ being diffusely present in the clot/dura-clot interface. The rest of the histomorphological features were grouped depending on their presence or absence. The demonstration of RBC containing macrophages and haemosiderin containing macrophages were considered positive only if they were located within the clot. A histomorphological feature if identified at least twice in each section was regarded as a positive finding. In the case of difference in observation regarding a morphological finding, an additional examination was done by each observer.

STATISTICAL ANALYSIS

Data was analysed using SPSS (SPSS 17.0 for Windows, Chicago, IL, USA). In all cases, a p< 0.05 was considered statistically significant. The cases were arbitrarily divided into groups about post-traumatic interval (PTI) into Group 1 (< 24h), Group 2 (24.1-48h), Group 3(48.1-72h), Group 4 (72.1-96h), and group 5 (>96h). Histomorphological features were correlated with post-traumatic interval groups using Chi-square test. One-way ANOVA was applied for comparison of RBCs and PMNs with PTI followed with Bonferroni correction for RBCs. Logistic regression of forensic relevant posttraumatic intervals was performed. Cases were divided into two groups with one group having a post-traumatic interval of lesser than 96 hours (n=64) and the other with a post-

traumatic interval of more than 96 hours (n=36). All the variants were correlated with the post-traumatic interval.

RESULTS

In our study the PTI ranged from a minimum of 5 hours to a maximum of 253 hours and the distribution of cases according to PTI has been presented in [Table/Fig-1a]. [Table/Fig-1-b-j] represents the frequency of different histomorphological features in comparison with the PTI groups.

Lysis of red blood cells was observed partly beginning at a PTI of 7 hours. The majority of the cases with complete lysis of RBCs were found to have a PTI greater than 96 hours. Bonferroni statistics was applied for post hoc multiple comparisons of intact, mixed and lysed groups of RBCs as the ANOVA table value was significant (F=27.619, p=0.0001). It was observed that there was significant difference between all the RBC groups i.e., the intact, mixed and the lysed groups (p=0.0001) [Table/Fig-2a-c].

PMN were observed from the minimum PTI to the maximum PTI. There were no cases in which neutrophils were very scarce or absent in our study. Few cases (n=8) showed more than three clusters of neutrophils even in the early PTI (<24h). But for the rest of the cases, the count varied with PTI initially being few, then gradually increasing with the PTI and finally decreasing at higher PTI One-way ANOVA revealed no difference between the three groups (1+,2+, and 3+) of PMN (F=1.320, p=0.272) [Table/Fig-3a-c].

Macrophages, Red Blood Cells containing macrophages, haemosiderin containing macrophages, fibroblast, collagenous fibers, early membrane formation, endothelial proliferation were first observed at a PTI of 17.3 hours, 24.5hours, 80 hours, 89.5

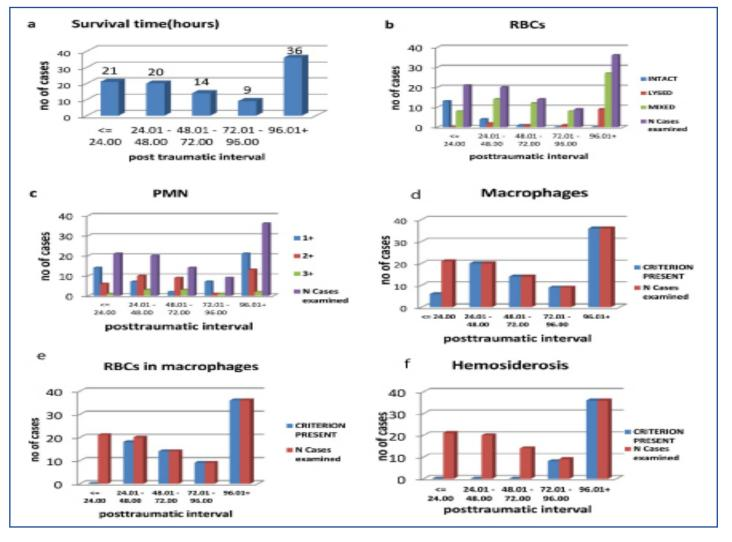

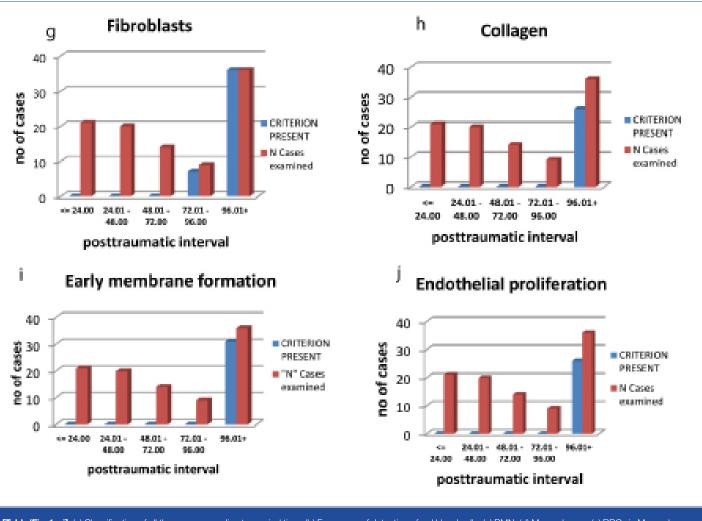

[Table/Fig-1a-j]: (a) Classification of all the cases according to survival time, (b) Frequency of detection of red blood cells, (c) PMN, (d) Macrophages, (e) RBCs in Macrophages, (f) Hemosiderin containing macrophages, (g) Fibroblast, (h) Collagenous fibers, (i) Early membrane formation, (j) Endothelial proliferation in the subdural hemorrhage about post-traumatic interval (hours).

hours, 110.5 hours, 114.5 hours and 123 hours respectively, up to the last case. Also, all the criteria in our study had distribution-free tolerance intervals of more than 90%. [Table/Fig-4] All these histomorphological features were correlated with PTI groups and were statistically highly significant (p=0.0001) [Table/Fig-5a,b].

Logistic regression was deduced using all the histopathological variables with respect to time since the injury. The rate of successful classification was 93.8% for the group with a survival time of </=96 hours, and 100% for the group surviving more than 96 hours. The average success rate was 96%. Out of all the variants, only fibroblasts and early membrane formation were found to be significant [Table/Fig-6a-e].

DISCUSSION

There is an increasing awareness among the common public as well as the medical fraternity of the prevalence of traumatic brain injury and its clinical sequelae which have led to an exponential increase in the number of lawsuits and medico-legal cases. Microscopic study of the organization of the SDH verified against the time period can help us in the determination of its age. This determination can be especially valuable in the absence of a true history of the events along with other parameters for the determination of PTI.

The majority of the SDH cases which are encountered in routine practice have PTIs within the clinically classified acute and subacute phases [13]. In this study, all the cases were observed within the PTI period of 253 hours. The lysis of red blood cells was initially observed in the center of the clot and later along the periphery [Table/Fig-7a]. Although Walter et al., found intact red blood cells

Journal of Clinical and Diagnostic Research. 2016 Jul, Vol-10(7): HC01-HC07

even up to 4 months of PTI; their study did not consider it as criteria for the histological dating of SDHs in their study [7]. Fibrin strands were noted within a few hours of the occurrence of the SDH though was not quantified in this study.

As observed by Walter et al., during the early stages of trauma, the polymorphs are usually seen within or in the vicinity of the blood vessels of the meningeal dura [7]. Later they spread along the dura-clot interface and into the clot. But statistically, polymorphs did not correlate with the PTI groups in the present study [Table/ Fig-7b]. Also, neutrophils were observed in larger numbers in a few early cases. To explain the above phenomenon, one may hypothesize that the increase in the number of neutrophils may be due to the injury rather than a reaction to it. In simple terms, few of the circulating neutrophils in hemic proportions might have spilled into the subdural space at the moment of rupture of the bridging veins. This accumulation of the neutrophils along the dura-clot interface would have resulted in greater number of neutrophils observed in the early posttraumatic periods. The neutrophils which are reactionary to the injury appeared late and were accompanied by vascular alterations such as dilatation, endothelial swelling, emargination, and emigration, etc. (signs resembling inflammatory changes). Also, the biological function of leukocyte immigration is not known about traumatic brain injury and haemorrhage [14].

This study differed from the observations of Walter et al., in that the first detection of macrophage was made at the 12th hour [7]. This may be because CD68 monoclonal antibody was used to detect the presence of the same. Though Munro and Merritt made no mention of the duration of appearance of the macrophages,

Murali G Rao et al., Dating of Acute and Subacute Subdural Haemorrhage: A Histo-Pathological Study

	(a) Descriptive										
					95% Confidence Interval for Mean						
Time	N	Mean	Std. Deviation	Std. Error	Lower Bound	Upper Bound	Minimum	Maximum			
Intact	18	18.0278	12.41118	2.92534	11.8558	24.1997	5.00	52.50			
Lysed	8	185.0125	85.82143	30.34246	113.2640	256.7610	28.00	253.00			
Mixed	74	86.6716	55.77459	6.48366	73.7497	99.5935	7.00	245.00			
Total	100	82.1830	66.77513	6.67751	68.9334	95.4326	5.00	253.00			

(b)ANOVA								
PTI	Sum of Squares	df	Mean Square	F	p- value			
Between Groups	160168.246	2	80084.123	27.619	.0001			
Within Groups	281264.595	97	2899.635					
Total	441432.841	99						

	c) Post Hoc Tests									
	Multiple Comparisons (Bonferroni)									
	95% Confidence Interval									
(I) RBC	(J) RBC	Mean Difference (I-J)	Std. Error	p- value	Lower Bound	Upper Bound				
Intact	Lysed	-166.98472*	22.88111	.000	-222.7278	-111.2416				
	Mixed	-68.64384*	14.15186	.000	-103.1207	-34.1670				
Lysed	Lysed Mixed 98.34088 [°] 20.04092 .000 49.5171 147.1647									
Table/Fig-2a-cl: Res	ults -One-wavANOVA test	for BBC								

[Table/Fig-2a-c]: Results -One-wayANOVA test for RB0 (DF=degree of freedom,F=F-Value).

	(a) Descriptive									
					95% Confidence Interval for Mean					
PTI	Ν	Mean	Std. Deviation	Std. Error	Lower Bound	Upper Bound	Minimum	Maximum		
1+	50	91.7560	71.73034	10.14420	71.3705	112.1415	5.00	253.00		
2+	39	76.3897	65.87203	10.54797	55.0365	97.7430	6.30	243.80		
3+	11	59.2091	35.68250	10.75868	35.2373	83.1809	14.80	123.00		
Total	100	82.1830	66.77513	6.67751	68.9334	95.4326	5.00	253.00		

	(b) ANOVA								
PTI	Sum of Squares	df	Mean Square	F	p-value				
Between Groups	11696.833	2	5848.416	1.320	.272				
Within Groups	429736.008	97	4430.268						
Total	441432.841	99							

	(c) Post Hoc Tests								
	Post Hoc TestsMultiple Comparisons (Bonferroni)								
95% Confidence Interval									
(I) PMNs	(J) PMNs	Mean Difference (I-J)	Std. Error	p- value	Lower Bound	Upper Bound			
4.	2+	15.36626	14.21977	.848	-19.2760	50.0086			
1+	3+	32.54691	22.16657	.436	-21.4554	86.5493			
2+ 3+ 17.18065 22.72330 1.000 -38.1780 72.5393									
[Table/Fig-3a-c]: Resu	lts-One-way ANOVA test	for PMN.		·					

(DF=degree of freedom,F=F-Value).

the pigment-laden histiocytes appeared on the 5th day [9]. Engel et al., detected the macrophages as early as 6 hours in their study on the markers of macrophages in cases of closed head trauma [15]. Another study conducted to detect the macrophage reactivity of the dura and the SDH using immunohistochemistry revealed that the expression of major histo-compatibility complex (MHC) class II can be observed within the first 24 hours whereas the CD68 expression can be detected quantitatively in 24-48 hours following the trauma along the inner aspect of the dura [16].

Haemophagocytosis was first observed at 24.5 hours in the present study, compared to 20 hours and 72 hours by Walter et al., and Munro & Merritt studies respectively [Table/Fig-7c,d]. Perls stained sections were considered reliable as it could differentiate

between formalin pigments and the haemosiderin. Haemosiderin containing macrophages were detected at similar time periods as in Walter et al., study (79h) whereas it was detected around the 5th day by Munro and Merritt [Table/Fig-7e].

The first mesenchymal reaction was observed on the fourth day of PTI and was mainly characterized by proliferation and invasion of fibroblasts into the clot from the dural side. The fibroblasts were earliest detected at 89.5 hours in the present study compared to 120 hours by Walter et al. The same was observed by Munro and Merritt on the third day. These cells produce reticular and collagen fibers and mark the onset of early membrane formation at the dura-clot interfaces which are observable on the 5th day [Table/ Fig-7f,g], but its thickness was not quantified in the present study.

Murali G Rao et al., Dating of Acute and Subacute Subdural Haemorrhage: A Histo-Pathological Study

			Appearance (hours)		Number of cases with morphological	Distribution free tolerance interval with 95% reliability	
Histomorphological criteria		First	Last	- the observation period	alteration	(%)	
Red Blood Cells (RBC)	Intact	5	52.5		18		
-	Mixed	7	245	100	74	98	
-	Lysed	28	253		8		
Polymorphonuclear leukocytes	0	-	-		-		
-	1+	5	253	100	50	94	
-	2+	6.3	243.8		39		
-	3+	14.8	123		11		
Macrophages		17.3	253	100	86	98	
RBCs in Macrophages		24.5	253	100	79	97	
Hemosiderin containing macroph	nages	80	253	100	45	99	
Fibroblast		89.5	253	100	40	96	
Collagenous fibres		110.5	253	100	28	98	
Early membrane formation		114.5	253	100	26	97	
Endothelial proliferation		123	253	100	24	97	
[Table/Fig-4]: Overview of result	ts.				·		

	(a) Post traumatic Interval(hrs)								
		<= 24.00	24.01 - 48.00	48.01 - 72.00	72.01 - 96.00	96.01+	Total		
	Absent	14	0	0	0	0	14		
Macrophage	Present	7	20	14	9	36	86		
Fibrablast	Absent	21	20	14	5	0	60		
Fibroblast	Present	0	0	0	4	36	40		
DDC in measure have	Absent	21	0	0	0	0	21		
RBC in macrophage	Present	0	20	14	9	36	79		
	Absent	21	20	14	0	0	55		
Hemosiderosis	Present	0	0	0	9	36	45		
Callagan	Absent	21	20	14	9	12	76		
Collagen	Present	0	0	0	0	24	24		
O an illion of a manatic ra	Absent	21	20	14	9	8	72		
Capillary formation	Present	0	0	0	0	28	28		
Membrane formation	Absent	21	20	14	9	10	74		
	Present	0	0	0	0	26	26		

(b) Pearson Chi-Square Tests							
PTI Chi-square df p-value							
Macrophage	61.24	4	0.0001				
Fibroblast	90.741	4	0.0001				
RBCs in Macrophage	100	4	0.0001				
Hemosiderosis	100	4	0.0001				
Collagen	56.14	4	0.0001				
Capillary formation	69.136	4	0.0001				
Membrane formation 62.462 4 0.0001							
[Table/Fig-5a-b]: Correlation of histopathological features with post traumatic interval groups using Chi- square test.							

This reactive scarring process is accompanied by endothelial proliferation along the dural margins of the clot. Endothelial proliferation was observed much earlier in our study as compared to Munro and Merritt.

Overall, the observations of the present study deviates from the Munro and Merritt study in the fact that lysed RBCs, neutrophils, and macrophages were detected earlier in our study [9]. When compared to Walter et al., study, the main difference was in the observations regarding PMN as described previously [7].

A brief comparison of two studies on the dating of SDH reveals that the present study scores over the others in the way of

producing similar results using routine histopathology staining methods [Table/Fig-8]. Further the authors would like to propose a new classification of the SDH according to the histological features into forensically relevant acute, early subacute and late subacute stages. Till the engulfing of the red blood cells by the macrophages, the SDH may be called acute and from there on till the appearance of the membrane, the early subacute and once the neo-membrane has appeared it may be called late subacute, i.e. <24 hours, 24-114.5 hours, and >114.5 hours respectively in the present study.

Murali G Rao et al., Dating of Acute and Subacute Subdural Haemorrhage: A Histo-Pathological Study

www.jcdr.net

LIMITATION

The influence of hypothermia, shock, hypoxia, variations in the blood pressure, the effect of medications during emergency care, potential effects of associated injuries and failure of the internal organs were not evaluated. The variations in the hospital care and treatment, the mode of injuries (high velocity), have considerably changed over the years and hence could have contributed to the observed variations in spite of proper study design. These are also in part due to the active nature of such lesions and the diverse

(a) Dependent Variable Encoding					
Original Value Internal Value					
<= 96	0				
>96 1					

(b) Omnibus Tests of Model Coefficients							
Chi-square df Sig.							
Step 2	Step	13.641	1	.000			
	Block	2	.000				
	Model 118.318 2 .000						

(c) Model Summary						
Step -2 Log likelihood Cox & Snell R Square Nagelkerke R Square						
2 12.365ª .694 .951						

(d) Classification Table							
		Predicted					
		PTI		Percentage			
Observed		<= 96.00	96.01+	Correct			
PTI	<= 96.00	60	4	93.8			
	96.01+	0	36	100.0			
Overall Percentage				96.0			

(e) Variables in the Equation (Logistic Regression)								
Variable	в	S.E.	Model Log Likelihood	Change in -2 Log Likelihood	df	p-value		
Fibroblast	21.426	5188.890	-17.938	23.510	1	.0001		
Membrane formation	20.980	7218.871	-13.003	13.641	1	.0001		
Constant	-21.203	5188.890						
[Table/Fig-6a-e]: Results of logistic regression tables using histopathological variables with respect to time since injury (a-e).								

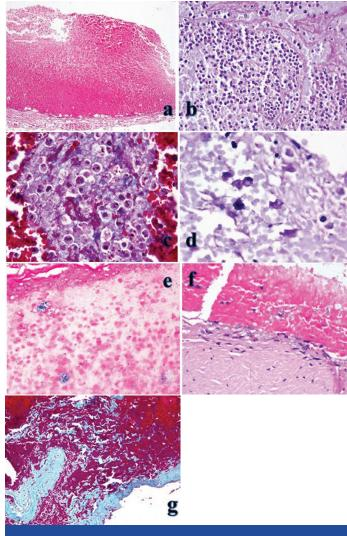

[Table/Fig-7a-g]: (a) Photomicrographs of acute SDH of <24 hrs duration is showing fresh hemorrhage with intact red blood cells. There is acute hemorrhage with alarge number of neutrophils seen on the dural side. (H&E x200) (H&E-hematoxylin and eosin). (b) Acute SDH (24-48hrs)-There is acute hemorrhage with fibrin infiltration. Many neutrophils (4+grade) and a few macrophages are seen (PAS, x400) (PAS-Periodic acid-Schiff) (c) Photomicrograph of SDH (4 days old) showing hemophagocytosis (Masson's trichrome x1000) (d) Photomicrograph of SDH (4 days old) showing hemophagocytosis (PAS x1000) (PAS-Periodic acid-Schiff). (e) Photomicrograph showing hemosiderin-laden macrophages in the SDH-6 day old. (Prussian blue-reaction x400) (f) Photomicrograph showing SDH (6 days old) having a 3-5 cells thick layer of fibroblastsat the dural-clot interface. (H&E, x400) (H&E-hematoxylin and eosin). (g) Photomicrograph showing SDH 8 days old. Infiltration of the collagen into the hematoma can be observed (Masson's trichrome, x200).

		Present study		Leestma [8]	Walter et al., [7]	
		Appearance (hours)		Appearance	Appearance (Min-minute, h-hours, d-day, m-month,y-year)	
Histomorphological criteria		First Last		(h-hours, d-days)	First	Last
Red Blood Cells (RBC)	Intact	5	52.5	36h		
	Mixed	7	245	3-5d	Omin	4m
	Lysed	28	253	15-17d		
Polymorphonuclear leukocytes	1+	5	253		2.5h	1m12d
	2+	6.3	243.8	-		
	3+	14.8	123			
Macrophages		17.3	253	24-48h	12h	30y
RBCs in Macrophages		24.5	253	3-4d	20h	1m2d
Hemosiderin containing macrophages		80	253	5d	3d7h	30y
Fibroblast		89.5	253	3d	5d	28y
Collagenous fibres		110.5	253	3-5d	5d	30y
Early membrane formation		114.5	253	4d	5d	30y
Endothelial proliferation		123	253	10-15d	5d	6у
Total no. of cases examined during the observation period		100		105	222	
[Table/Fig-8]: Dating of SDH -Compa	arison with previous stud	ies.		· · ·		

manner in which trauma victims respond to injury. Also due to the short PTI in our study, the role of rebleeding could not be accounted completely in influencing the histological observations about post-traumatic interval.

CONCLUSION

Though this study was limited to cases with shorter PTIs, there was an apparent correlation between the frequency of a given histomorphological phenomenon and the length of the PTI. Thus we can conclude that histopathology remains the primary tool for estimating the PTIs in SDHs. Further in developing countries, routine staining scores over immunohistochemistry considering cost effectiveness and requirement of technical expertise. For future prospects a long-term study involving more number of cases will help in the better understanding of the overlapping histomorphological characteristics of the SDH with relation to time using routine methods. This study could be extended to cases below 18 years. of age, where its importance is as much as that in the adult age group. Also, additional criteria may be established using other staining methods and by the electron microscope.

REFERENCES

 World Health Organization. Regional Office for South-East Asia. Regional Report on Status of Road Safety: The South-East Asia Region. New Delhi, India; 2009.

[2] Kraus JF. Epidemiology of head injury. Cooper PR, ed. Head Injury. 2nd ed. Baltimore: Lippincott Williams & Wilkins; 1987. 1.

- [3] Feliciano DV, Moore EE, Mattox KL. Trauma. 3rded. McGraw-Hill: 1996.
- [4] Gururaj G, Reddi MN, Aeron Thomas A. Epidemiology of road traffic injuries in Bangalore. Proceeding of the 5th world conference on injury prevention and control. New Delhi: Mc Millan Publishers 2000.
- [5] Kraus JF. Epidemiology of head injury. Cooper PR, ed. Head Injury. 3rd ed. Baltimore: Lippincott Williams & Wilkins; 1993. 1-25.
- [6] Oehmichen M. Vitality and time course of wounds. *Forensic SciInt.* 2004; 144:221-31.
- [7] Walter T, Meissner C, Oehmichen M. Pathomorphological staging of SDHs: statistical analysis of posttraumatic histomorphological alterations. *Leg Med.* 2009;11:56-62.
- [8] Leestma J eds. Forensic neuropathology. New York: Raven Press;1988.
- [9] Munro D, Merritt H. Surgical pathology of SDH: based on a study of one hundred and five cases. *Arch Neurol Psychiatr.* 1936;35:64-78.
- [10] Lee K, Bae W, Doh J. The Computer tomographic attenuation and the age of subdural haematomas. JKMS. 1997;12:353-59.
- [11] Scotti G, Terbrugge K, Melancon D, Belanger G. Evaluation of the age of subdural haematomas by computerized tomography. J Neurosurg. 1977;47:311-15.
- [12] Bergstrom M, Ericson K, Levander B, Svendsen P. Computed tomography of cranial subdural and epidural haematomas: variation of attenuation related to time and clinical events such as rebleeding. *J Comput Assist Tomogr.* 1977; 1:449-55.
- [13] Shkrum M, Ramsay D. Forensic pathology of trauma: Common Problems for the Pathologist. Totowa, New Jersey: Humana Press; 2007.
- [14] Uhl MW, Biagas KV, Grundl PD, et al. Effects of neutropenia on edema, histology, and cerebral blood flow after traumatic brain injury in rats. *J Neurotrauma*. 1994;11:303-15.
- [15] Engel S, Wehner HD, Meyermann R. Expression of microglial markers in the human CNS after closed head injury. *Acta Neurochir.* 1996;66:89-95.
- [16] Al-Sarraj S, Mohamed S, Kibble M, Rezaie P. Subdural haematoma (SDH): assessment of macrophage reactivity within the dura mater and underlying haematoma. *Clin Neuropathol.* 2004;23:62-75.

PARTICULARS OF CONTRIBUTORS:

- 1. Assistant Professor, Department of Forensic Medicine, Post Graduate Institute of Medical Education and Research, Chandigarh, India.
- 2. Professor and Head of Department, Department of Forensic Medicine, Post Graduate Institute of Medical Education and Research, Chandigarh, India.
- 3. Professor and Head of Department, Department of Histopathology Post Graduate Institute of Medical Education and Research, Chandigarh, India.
- 4. Professor, Department of Statistics, Panjab University, Chandigarh, India.

NAME, ADDRESS, E-MAIL ID OF THE CORRESPONDING AUTHOR: Dr. Dalbir Singh,

Professor and Head of Department, Department of Forensic Medicine, Research Block B, Post Graduate Institute of Medical Education and Research, Chandigarh, 160012, India. E-mail: drdalbirsingh@hotmail.com

FINANCIAL OR OTHER COMPETING INTERESTS: None.

Date of Submission: Feb 26, 2016 Date of Peer Review: Apr 18, 2016 Date of Acceptance: May 20, 2016 Date of Publishing: Jul 01, 2016